

**VETGOLD CASE REPORT:**

**Case # 6**

**Patient:** Bovine (Holstein Dairy cow)

**Condition:** Severe Udder Cleft Dermatitis

**Symptoms:** Large non- healing ulcerated wound on Udder of lactating Daily Cow  
Pain Bleeding, Loss of milk production  
Possible loss of Cow

**Treatment:**

Treatment with VETGOLD application to area twice daily during milking

**Date:** Started applying Vetgold





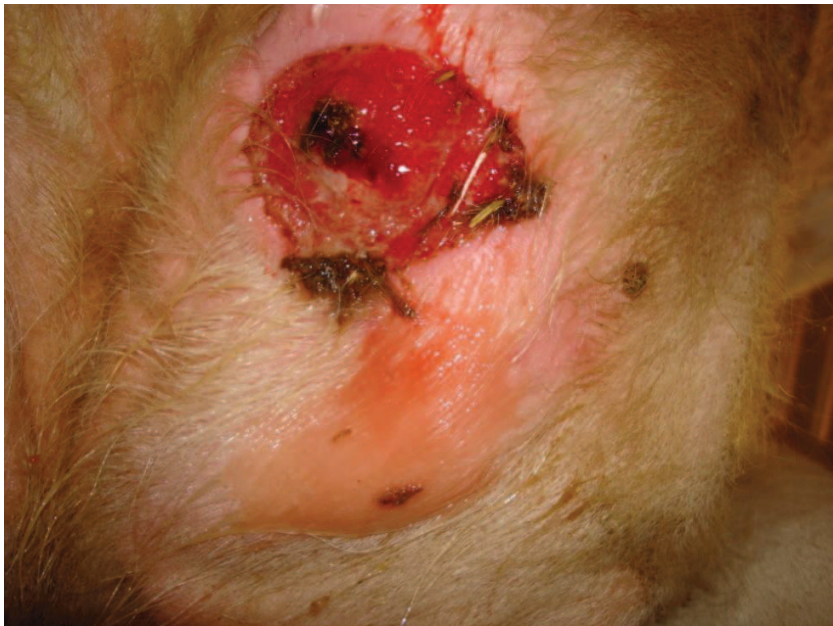

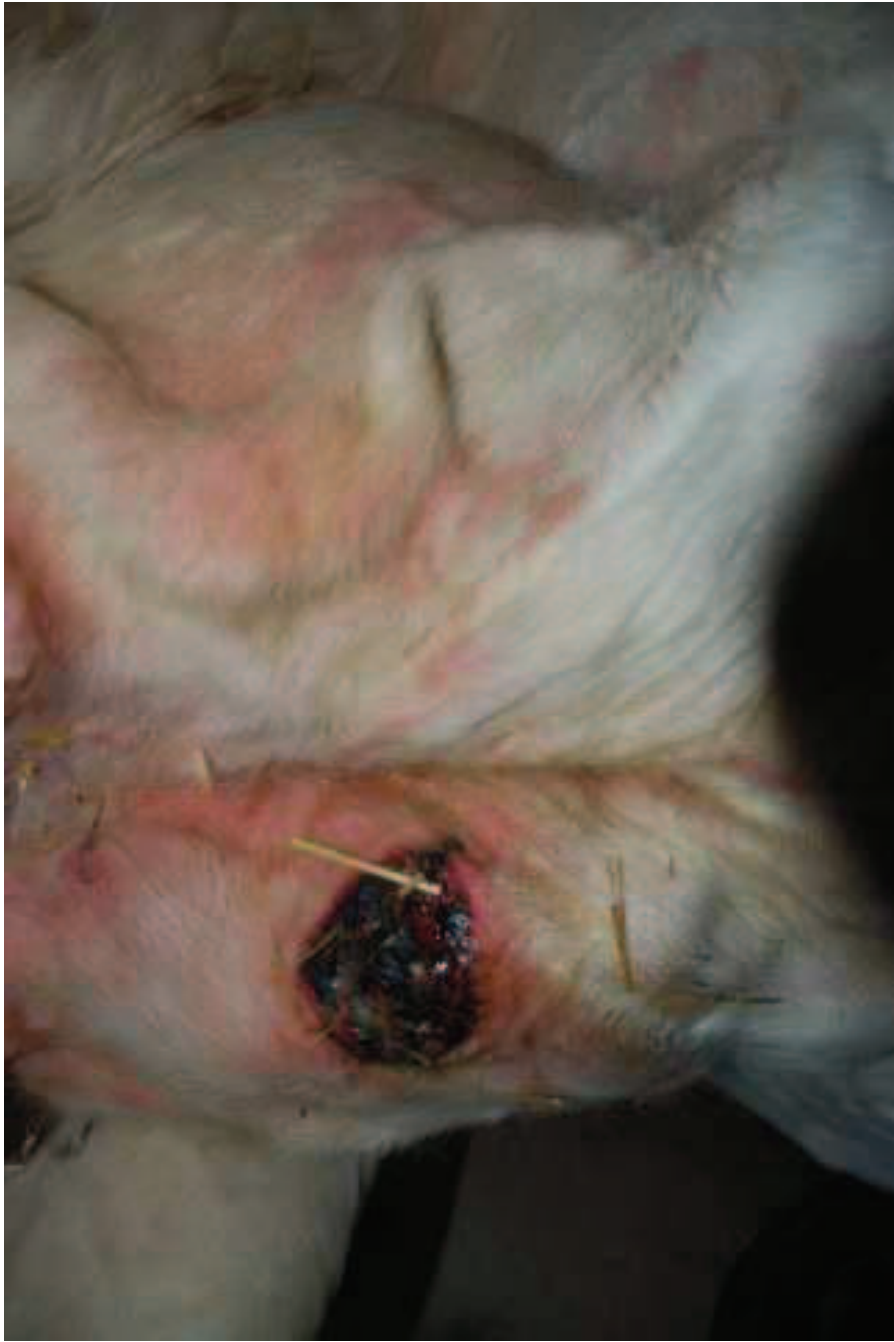

**7 Days after starting Vetgold Application**



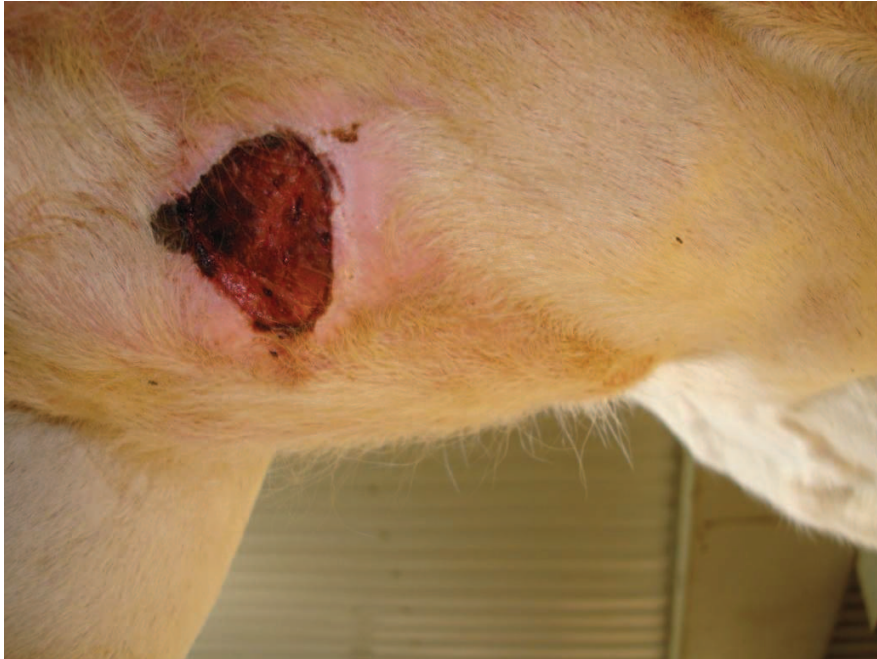

**Results & Recommendations:**

Lesion was fully healed after 21 days

Dr Mark Teeger BSc BVsc  
Dr Mike Cormier DVM  
Mr Bruce Wulfsohn  
NVP Canada