

**VETGOLD CASE REPORT:**

**Case # 4**

**Patient:** Name: Brandy      **Breed:** Male, Canine, Shiba Inu

**Condition:**      Necrotizing lesion on toe

**Symptoms:**      Severe pain, swelling, licking, infection of front foot



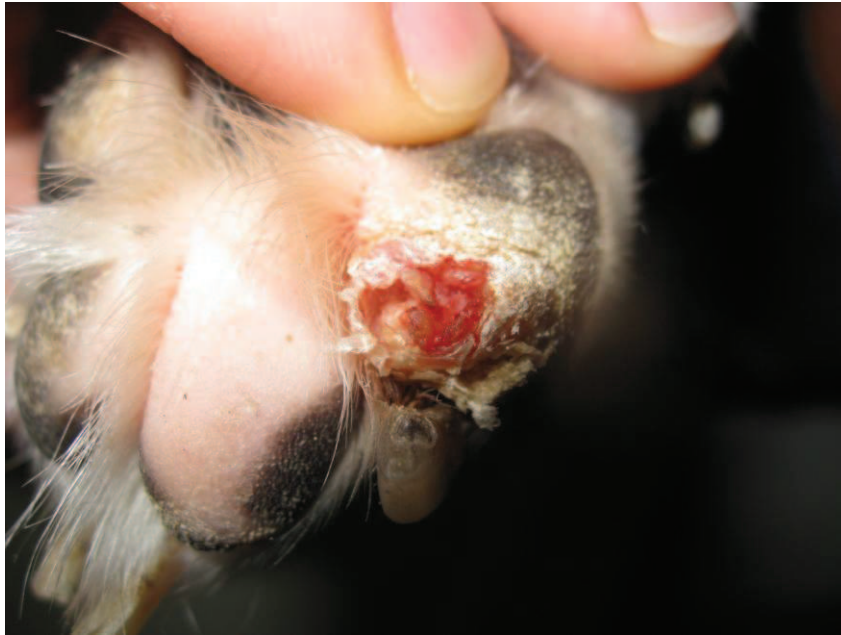

**Treatment:**

Daily wound care, cleaning and bandaging, Antibiotics and treatment with VETGOLD each time the bandage was changed

**Date:** Started applying Vetgold



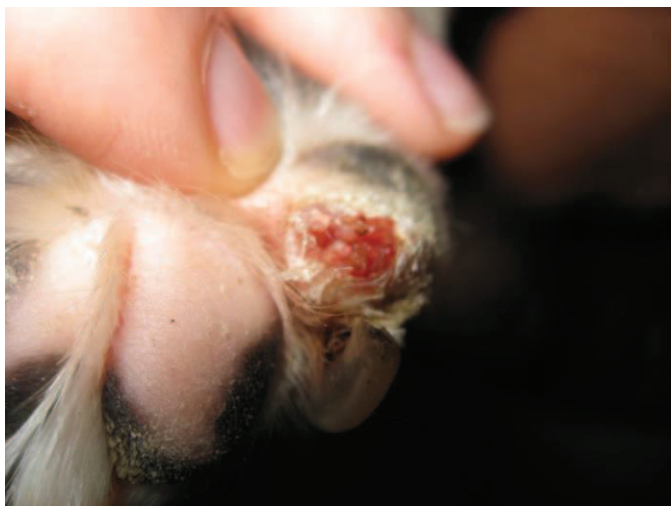

**Day 7 - Applying VetGold**



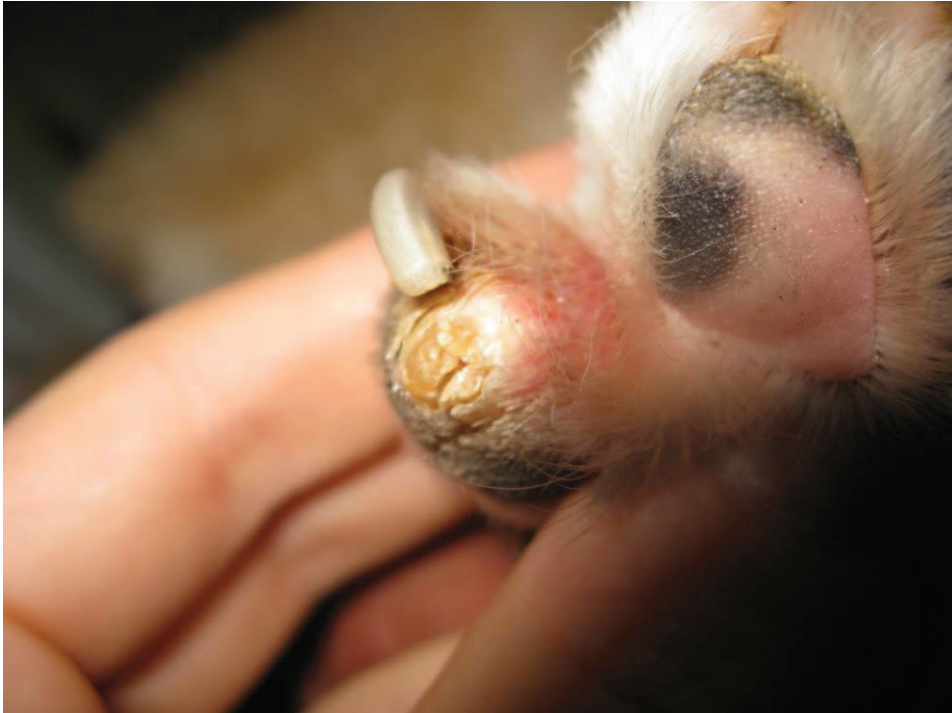

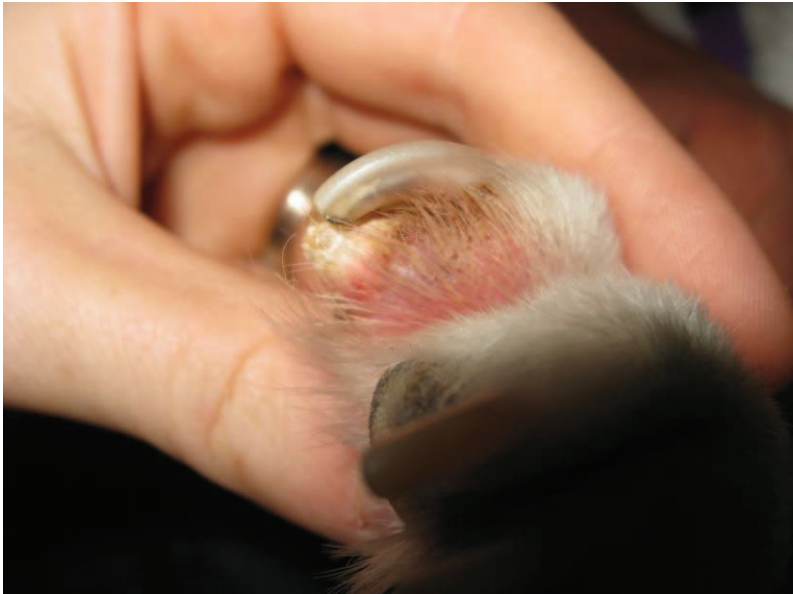

**Day 14 – applying Vetgold**



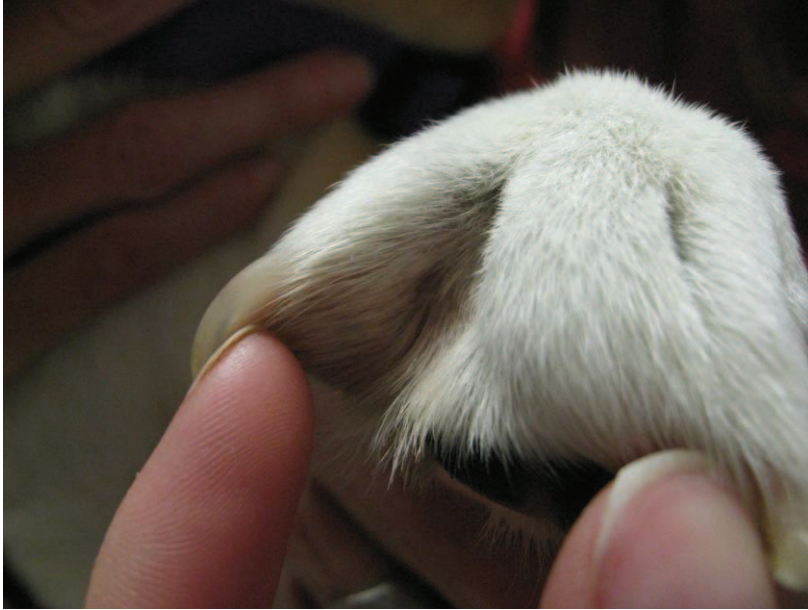

**Results & Recommendations:**

Lesion was fully healed after 12 days

Dr Mark Teeger BSc BVsc  
Dr Mike Cormier DVM  
Mr Bruce Wulfsohn  
NVP Canada