

### **An Open Wound Case treated by VetGold Cream**

This dog was hit by car and a wound on his right back leg would not heal while bandaged for a period of two months, the dog's owner Mr. Cornney Wheeler has brought the dog to Dr. Nitzan Croter at MediVet clinic in London. The bandage was removed and the wound was treated as an open wound with VetGold application twice daily for a period of 5 weeks.

#### **Before with bandage**



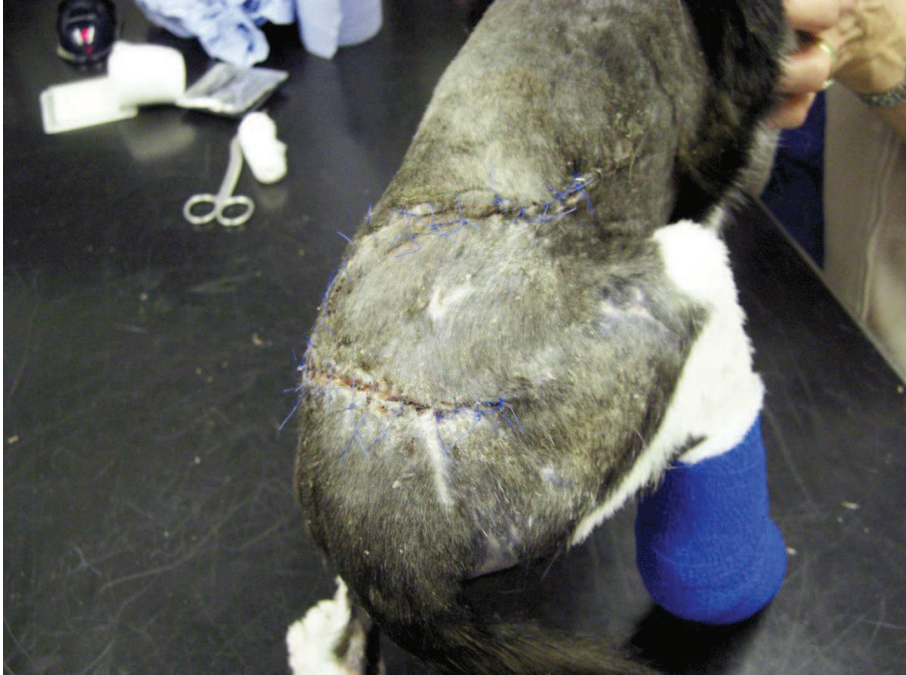

#### **Without bandage**





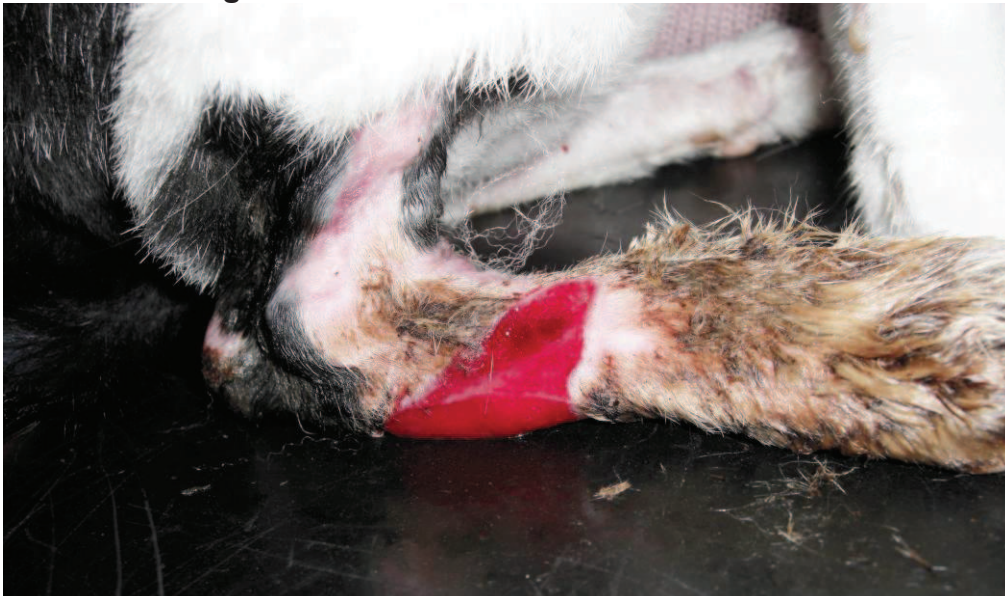

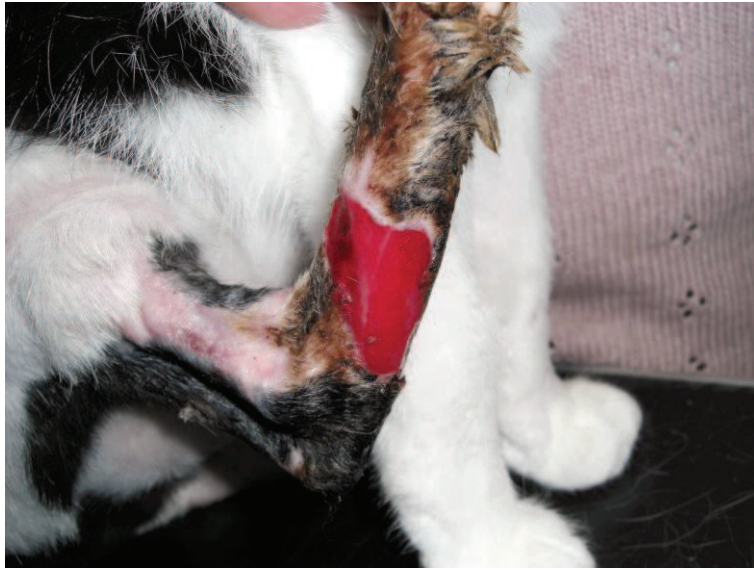

**After one week**



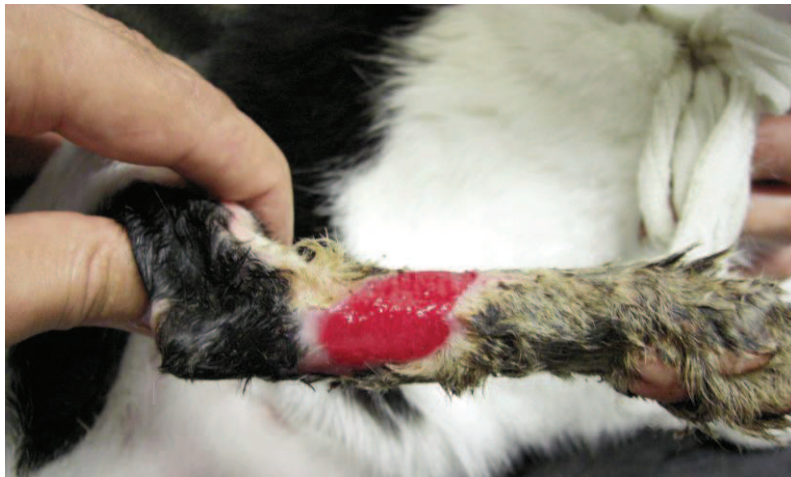

**After 5 weeks**

